Question 12 pts

A 6-year-old female presents to the clinic with sore throat. The point of care test for Group A Streptococcal infection is positive. Which of the following indicates the expected lymphadenopathy presentation in this case?

Group of answer choices

0

Bilateral, tender, mobile anterior cervical lymphadenopathy

Unilateral, non-tender, fixed occipital lymphadenopathy

O

Bilateral, non-tender, shotty supraclavicular lymphadenopathy

ā

Lymphadenopathy is not normally encountered in those diagnosed with Streptococcal Pharyngitis

Flag question: Question 2

Question 22 pts

Which of the following changes are expected in vision as part of the normal aging process?

Group of answer choices

Q.

Cataracts

0

Glaucoma

Ö

Blurring of near vision

Macular Degeneration

Flag question: Question 3

Question 32 pts

Identify the anatomical structure in this image between both of the examiner's hands and fingertips.

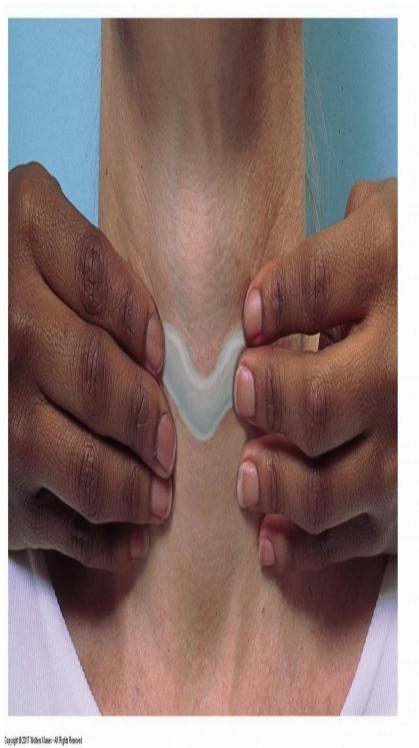

Group of answer choices

Cricoid cartilage